



**PATIENT PRESENTING CLINICAL SIGNS**

Jackson Klehm History: Chronic vomiting, weight loss.

**SPECIES** Physical Examination: N/A.

Canine Urinalysis: N/A.

CBC: Normal.

**BREED** Serum Biochemistry: Normal.

Labradoodle Radiographic Findings: N/A.

**SEX**

MN

**AGE**

9 years

**WEIGHT**

49.5 #

**INTERPRETED BY**

Remo Lobetti, BVSc,  
MMedVet (Med), PhD,  
Dipl. ECVIM

**ULTRASONOGRAPHIC EXAMINATION OF THE ABDOMEN**

**Urinary System**

Full urinary bladder with a normal thickness and appearance of the wall. Normal anechoic urine with no sediment or uroliths evident.

Normal trigone area, proximal urethra, and iliac blood vessels.

Normal iliac lymph nodes. Ureters not visualized.

Normal renal size (left 6.3 cm, right 6.9 cm), echogenic appearance, cortico-medullary differentiation, blood flow, capsule, and pelvis.

**Reproductive System**

Small hypoechogenic prostate.

**IMAGING PERFORMED BY**

Jessica Miller

**Adrenal Glands**

Normal shape, echogenic appearance, position, and size. Left 2.32 x 0.74 cm, right 2.68 x 0.8 cm.

**HOSPITAL NAME**

Basking Ridge Animal  
Hospital

**Spleen**

Normal size and echogenic appearance. Smooth homogenous parenchyma, regular curvilinear capsule, and normal vasculature. No evidence of inflammatory, neoplastic, infarction, or infiltrative changes noted.

**REFERRING VET**

Dr Hollo

**Liver**

Normal size, echogenic appearance, portal markings and regular curvilinear capsule. No nodules or masses evident. Full gall bladder containing small amount of hyperechogenic sediment. Normal thickness and echogenic appearance of the gall bladder wall. Normal bile duct.

**INVOICE**

303461

**Gastrointestinal**

**DATE**

10/5/22

Normal appearance of the stomach, duodenum, ileo-cecal junction, and colon with no loss of layering, normal wall thickness and peristaltic activity and no distension of the lumen. Irregular and thickened section of the small intestine with small amount of ingesta proximal to it, no loss of layering, and hyperechogenic appearance of the surrounding mesentery. Rest of the small intestine has a normal appearance and thickness.



**PATIENT** *Pancreas*

Jackson Klehm Normal size and echogenic appearance. Regular capsule. Normal echogenic appearance of the mesentery and fat surrounding the pancreas.

**SPECIES** *Free Abdomen*

Canine No mesenteric lymphadenomegaly.  
No ascites.

**BREED**

Labradoodle

**ULTRASONOGRAPHIC FINDINGS**

**SEX** Primary Findings:

- Intestinal mass.

MN

**AGE** Secondary Findings:

- Gall bladder sediment.

9 years

**WEIGHT** INTERPRETATION OF THE FINDINGS & FURTHER RECOMMENDATIONS

49.5 # Etiologies for the intestine would be focal perforation, granuloma, and neoplasia.

**INTERPRETED BY** Further assessment would be FNA of the section of the intestine and 3-view thoracic radiographs. Laparotomy should be considered which could be both diagnostic and therapeutic.

Remo Lobetti, BVSc,  
MMedVet (Med), PhD,  
Dipl. ECVIM

Specific therapy would be dependent on an etiological diagnosis.

**IMAGING PERFORMED BY**

Jessica Miller

**HOSPITAL NAME**

Basking Ridge Animal  
Hospital

**REFERRING VET**

Dr Hollo

**INVOICE**

303461

**DATE**

10/5/22



**PATIENT IMAGES**

Jackson Klehm **Small intestine**

**SPECIES**

Canine

**BREED**

Labradoodle

**SEX**

MN

**AGE**

9 years

**WEIGHT**

49.5 #



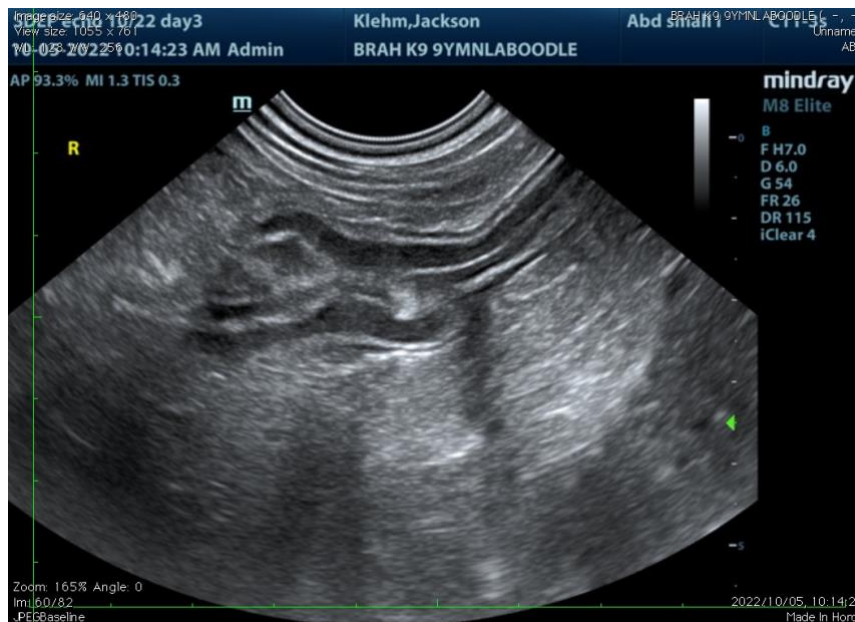

**INTERPRETED BY**

Remo Lobetti, BVSc, MMedVet (Med), PhD, Dipl. ECVIM

The information and recommendations provided are based on the images presented by the referring veterinarian. No evaluation can be communicated regarding pathology that was not visible in the image/video clips provided.

**IMAGING PERFORMED BY**

Jessica Miller

Thank you for this referral. If the clinical or image interpretation does not parallel your findings or if I can be of any further assistance, please contact me.

**HOSPITAL NAME**

Basking Ridge Animal Hospital

**Remo Lobetti, BVSc, MMedVet (Med), PhD, Dipl. ECVIM (Internal Medicine)**  
[rlobetti@mweb.co.za](mailto:rlobetti@mweb.co.za)

**REFERRING VET**

Dr Hollo

**INVOICE**

303461

**DATE**

10/5/22